Charleston Mobile Veterinary Services
IN PARTNERSHIP WITH SONOPATH VETERINARY ULTRASOUND

SonoPath FOSTERING THE ART OF VETERINARY MEDICINE
www.charlestonmobile.net
info@charlestonmobile.net
800.403.5408

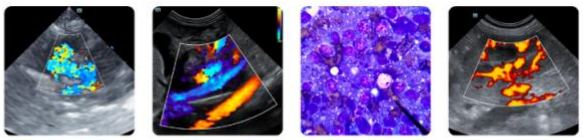

Clinical Sonography & Telecytology
Educational Teleconsultation Services™

PATIENT

Woodsen Blankenship

SPECIES

Canine

BREED

Beagle

SEX

Neutered Male

AGE

9 years 11 mos

WEIGHT

69.8 lbs

INTERPRETED BY

Andrea Nicastro DVM
Diplomate ACVIM
(Sm Animal Internal Med)

IMAGING PERFORMED BY

Andrea Nicastro DVM
Diplomate ACVIM
(Sm Animal Internal Med)

HOSPITAL NAME

Dunes VC

REFERRING VET

Dr Devin Soileau

INVOICE

22876

DATE

4-17-26

PRESENTING CLINICAL SIGNS

Patient is asymptomatic. Routine bloodwork revealed an ALP of 636. CBC unremarkable. T4 0.8. 4dx negative.

ULTRASONOGRAPHIC EXAMINATION OF THE ABDOMEN

Urinary System

The urinary bladder wall is normal in thickness. The mucosal surface is smooth. The bladder is moderately distended. Luminal contents are mostly anechoic. No cystic calculi are observed. The region of the trigone and the proximal urethra, visible to a depth of 4.0-5.0 cm, are normal.

The prostate is normal in size (0.70 cm in width) and shape. Parenchyma is homogenous. The prostatic urethra appears normal without evidence of dilation or obstruction.

The left kidney is normal in size (6.69 cm in length) with a normal shape, architecture and smooth peripheral margins. There is a normal 1:3 cortex to medulla ratio with minimal loss of corticomedullary distinction. There is no evidence of pyelectasia, nephroliths, infarcts or hydroureter. Renal vasculature is normal.

The right kidney is normal in size (6.79 cm in length) with a normal shape, architecture and smooth peripheral margins. There is a normal 1:3 cortex to medulla ratio with minimal loss of corticomedullary distinction. There is no evidence of pyelectasia, nephroliths, infarcts or hydroureter. Renal vasculature is normal.

Adrenal Glands

The left adrenal gland is normal in size (0.49 cm at cranial pole) (0.59 cm at caudal pole) with a normal shape and homogenous parenchyma. The glandular echogenicity and detail are unremarkable. Capsule, cortex, and medullary definition are normal. The phrenicoabdominal vein and surrounding vasculature are normal.

The right adrenal gland is normal in size (0.86 cm at cranial pole) (0.64 cm at caudal pole) with a normal shape and homogenous parenchyma. The glandular echogenicity and detail are unremarkable. Capsule, cortex, and medullary definition are normal. The phrenicoabdominal vein and surrounding vasculature are normal.

Spleen

The spleen is normal in size (1.44 cm in width at the level of the hilus) with a normal capsular contour. There is appropriate echogenicity and echotexture. No focal lesions are observed. Splenic vasculature is normal.

Liver

The liver is subjectively prominent in size with swollen curvilinear peripheral contours. The parenchyma is isoechoic relative to the spleen and exhibits mild heterogeneity. No distinct focal lesions are observed. Hepatic vasculature and biliary tracts are of normal volume with no evidence of congestion. The portal vein to caudal vena cava ratio is approximately 1: 1.

The gallbladder lumen is moderately distended. The wall is thin and smooth. A scant amount of echogenic debris is observed within the lumen. The cystic and common bile ducts are normal/not seen.

Gastrointestinal

The gastric lumen is not distended. The gastric wall and pylorus are normal in thickness with a normal layering pattern. The pyloric outflow tract is patent. The small intestinal lumen is not dilated. The small intestinal wall is normal in thickness with a normal layering pattern and appropriate mural detail. Discreet masses are not identified. The ileocecocolic junction and colonic wall are normal. There is no evidence of

PATIENT

Woodsen Blankenship

SPECIES

Canine

BREED

Beagle

SEX

Neutered Male

AGE

9 years 11 mos

WEIGHT

69.8 lbs

INTERPRETED BY

Andrea Nicastro DVM
Diplomate ACVIM
(Sm Animal Internal Med)

IMAGING PERFORMED BY

Andrea Nicastro DVM
Diplomate ACVIM
(Sm Animal Internal Med)

HOSPITAL NAME

Dunes VC

REFERRING VET

Dr Devin Soileau

INVOICE

22876

DATE

4-17-26

an obstructive pattern.

Pancreas
The region of the pancreas is isoechoic relative to surrounding omental fat. No obvious parenchymal abnormalities are observed. There is no evidence of regional inflammation or effusion.

Lymph Nodes
The abdominal lymph nodes are normal/not visible.

Free Abdomen
The peritoneal cavity is normal. There is no evidence of inflammation or effusion.

Other
A brief echocardiogram reveals no evidence of pericardial effusion or obvious right atrial/auricular mass.

ULTRASONOGRAPHIC FINDINGS

The diffuse hepatic changes are non-specific and could be consistent with vacuolar hepatopathy, regenerative nodular hyperplasia, and/or age-related remodeling. Inflammatory disease, infiltrative neoplasia and other hepatopathies are considered less likely.

INTERPRETATION OF THE FINDINGS & FURTHER RECOMMENDATIONS

If an aggressive approach is desired, hepatic tissue sampling (i.e., aspirates or biopsies) can be considered. However, results may be of low yield. Alternatively, if a more conservative approach is desired, consider serial monitoring (i.e., every 3-4 months) of the patient's liver values. If liver values continue to increase, a repeat abdominal ultrasound +/- hepatic tissue sampling may be warranted.

Charleston Mobile Veterinary Services
IN PARTNERSHIP WITH SONOPATH VETERINARY ULTRASOUND

SonoPath
FOSTERING THE ART OF VETERINARY MEDICINE
www.charlestonmobile.net
info@charlestonmobile.net
800.403.5408

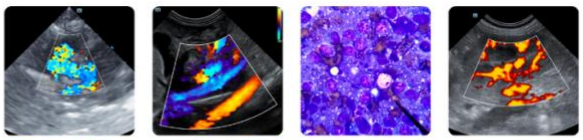

Clinical Sonography & Telecytology
Educational Teleconsultation Services™

PATIENT

Woodsen Blankenship

SPECIES

Canine

BREED

Beagle

SEX

Neutered Male

AGE

9 years 11 mos

WEIGHT

69.8 lbs

INTERPRETED BY

Andrea Nicastro DVM
Diplomate ACVIM
(Sm Animal Internal Med)

IMAGING PERFORMED BY

Andrea Nicastro DVM
Diplomate ACVIM
(Sm Animal Internal Med)

HOSPITAL NAME

Dunes VC

REFERRING VET

Dr Devin Soileau

INVOICE

22876

DATE

4-17-26

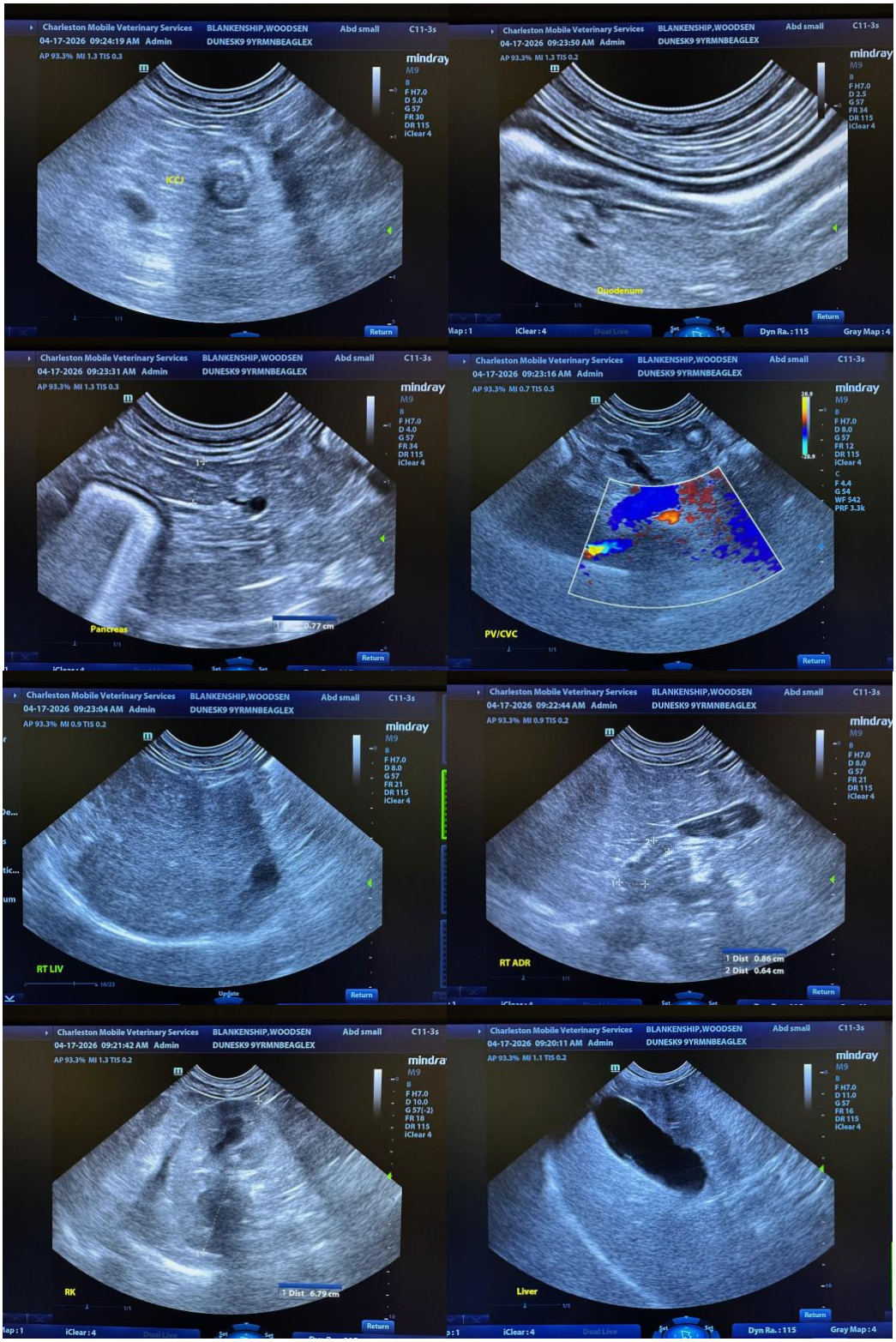

Charleston Mobile Veterinary Services
IN PARTNERSHIP WITH SONOPATH VETERINARY ULTRASOUND

SonoPath
FOSTERING THE ART OF VETERINARY MEDICINE
www.charlestonmobile.net
info@charlestonmobile.net
800.403.5408

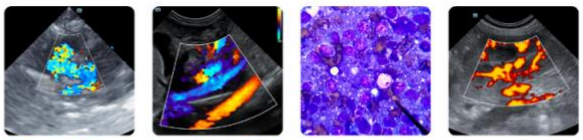

Clinical Sonography & Telecytology
Educational Teleconsultation Services™

PATIENT

Woodsen Blankenship

SPECIES

Canine

BREED

Beagle

SEX

Neutered Male

AGE

9 years 11 mos

WEIGHT

69.8 lbs

INTERPRETED BY

Andrea Nicastro DVM
Diplomate ACVIM
(Sm Animal Internal Med)

IMAGING PERFORMED BY

Andrea Nicastro DVM
Diplomate ACVIM
(Sm Animal Internal Med)

HOSPITAL NAME

Dunes VC

REFERRING VET

Dr Devin Soileau

INVOICE

22876

DATE

4-17-26

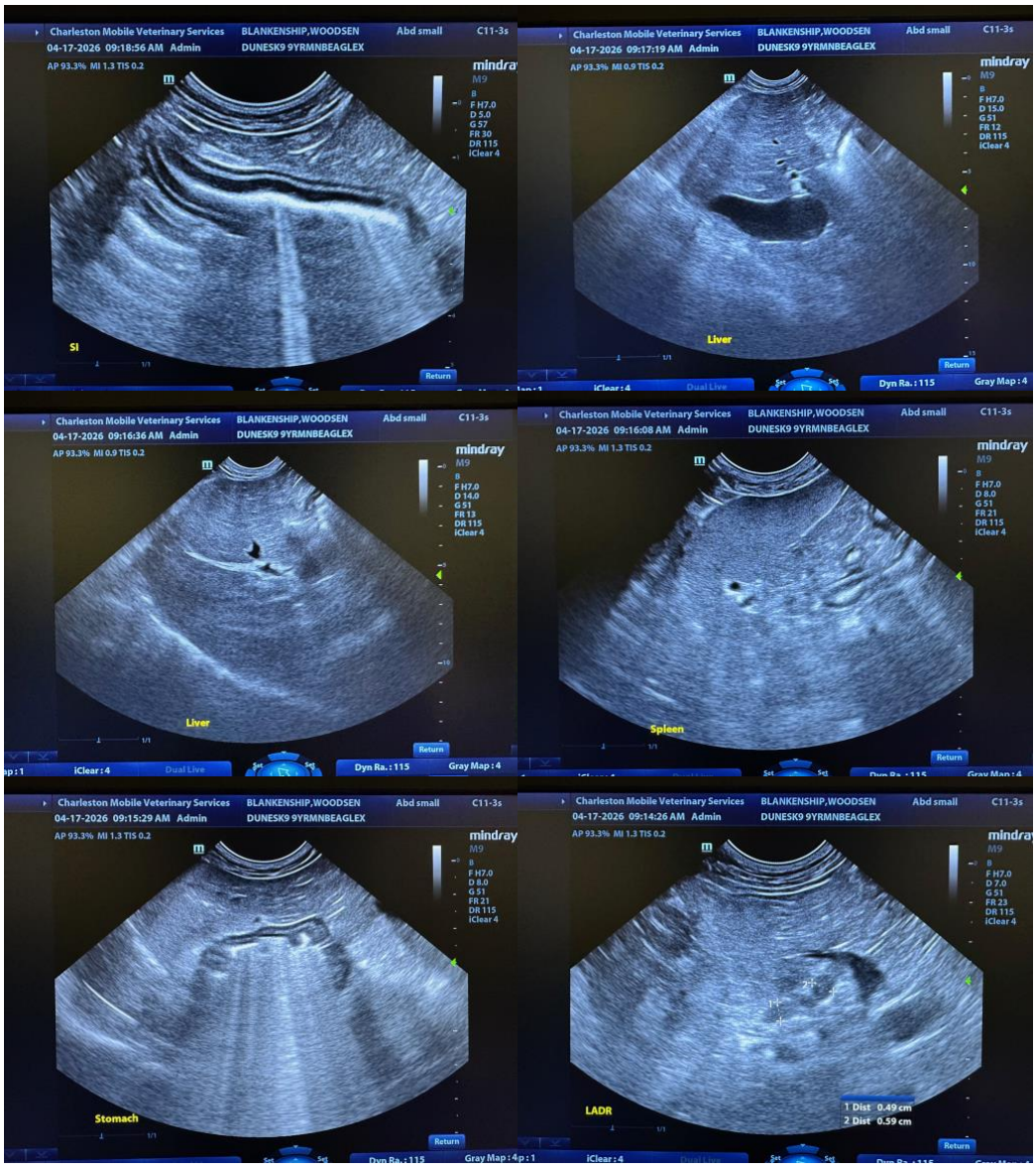

Charleston Mobile Veterinary Services
IN PARTNERSHIP WITH SONOPATH VETERINARY ULTRASOUND

SonoPath FOSTERING THE ART OF VETERINARY MEDICINE
www.charlestonmobile.net
info@charlestonmobile.net
800.403.5408

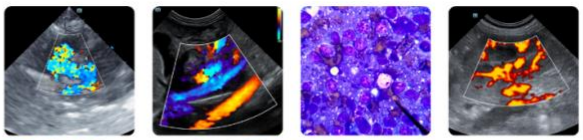

Clinical Sonography & Telecytology
Educational Teleconsultation Services™

PATIENT

Woodsen Blankenship

SPECIES

Canine

BREED

Beagle

SEX

Neutered Male

AGE

9 years 11 mos

WEIGHT

69.8 lbs

INTERPRETED BY

Andrea Nicastro DVM
Diplomate ACVIM
(Sm Animal Internal Med)

IMAGING PERFORMED BY

Andrea Nicastro DVM
Diplomate ACVIM
(Sm Animal Internal Med)

HOSPITAL NAME

Dunes VC

REFERRING VET

Dr Devin Soileau

INVOICE

22876

DATE

4-17-26

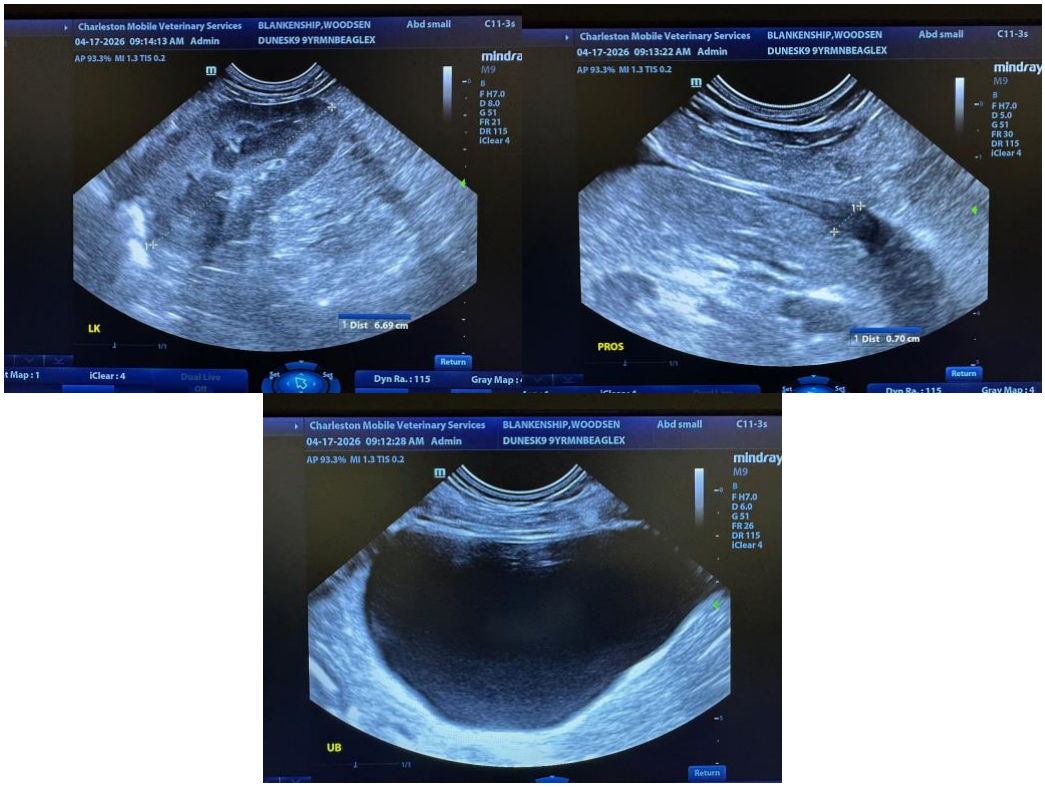

The information and recommendations provided are based on the images presented by the referring veterinarian/sonographer. No evaluation can be communicated regarding pathology that was not visible in the image/video clips provided.

Thank you for this referral. If the clinical or image interpretation does not parallel your findings or if I can be of any further assistance, please contact me.

Andrea Nicastro, MPH, DVM, Diplomate DACVIM (Small Animal Internal Medicine)
info@SonoPath.com